





डा. बी. आर. अम्बेडकर संस्थान रोटरी कैंसर अस्पताल
Dr. B.R. Ambedkar Institute Rotary Cancer Hospital
अ. र. कैंसर अस्पताल

ICAL

OPR-6

उपनाम / Unit

विभाग / Dept

नाम / Name

उपनाम / Unit

ICCH No. 18774

Class: Postgraduate Medical Oncology Course

Dept: MEDICAL ONCOLOGY

General

नाम: रुद्रनाथ शुक्ल

Name: RUDRANATH SHUKLA

DOB: 05/05/1961

DR. B.R.A. INSTITUTE, NEW DELHI

Reg. Date: 09/11/2013

Class No. 2013/044



ICCHP-107046717

Sex: Age: 62 Yr

Room: 1 (3A&B, Morning)

REMARKS

Up No

Date: 11/10/2023

निदान / Diagnosis

B/L RB (L > R)

दिनांक / Date

उपचार / Treatment

RUDRANATH SHUKLA 11/10



107046717-372

09 OCT 2023

Ht: 182 cm
Wt: 100 kg

CBC, RFT, UFT

Vital markers

K/U on 19/10/23 = reports

date

11/10/2023

C, UEC

aj. Emeset 1.5mg iv

aj. Dena 1.5mg iv

aj. VCR 0.5 mg iv

aj. Etoposide 100mg in 250ml STD over 1hr

aj. CARBOPLATINUM 1.5mg in 250ml STD over 1hr

Rest chemotherapy

sup Emeset

(1mg/ctml)

Std 80-0-0 Y

New post op
day long
ground (L)

08/11/23

F/U
21/11/2023

2 (RFT)

report

आपदान जीवन का बहुमूल्य उपहार / ORGAN DONATION - A GIFT OF LIFE

O.R.B.O. AIIMS, 26588360, 26593444, www.orbo.org Helpline - 1060 (24 hrs service)

बाहर से आने वाले रोगियों के लिए धरमशाला की सुविधा उपलब्ध है / Dharamshala facility is available for outstation patients

दिनांक - Date

उपचार - Treatment



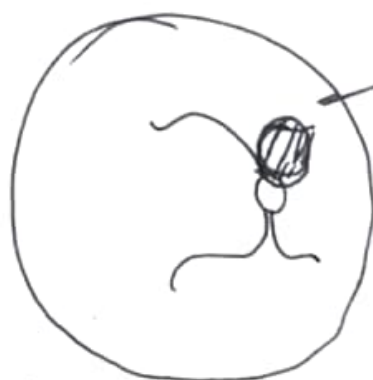

Novitoxen
seeds

GP B involving
Rose mayus

Adv

Mon/Thu

Refu to ~~Dr.~~ Dr. Sameer Balu
dir. for ~~Treatment~~ Chemotherapy

Parents seeing
No lower

→ GWA after 2 cycles of chemotherapy

→ Enucleation (E) to be planned
after surgery

नेत्र ईश्वरीय सर्वश्रेष्ठ उपहार है जिनका मनुष्य जीवन में दान करना परमश्रेष्ठ है।

इनकी पूर्ण रक्षा कीजिए ताकि ये आपकी रक्षा कर सकें।

Eyes are God's most precious gift to man kind and eye donation is the most noble deed.

Take full care of them so that they can take care of you.

VINDA, 400007

Cabin No. 10130290129750

Chair No. 1020100017

HUMAN GENOMAL IVH

W/O: ANAN MURAI

Date: 10/12/2023

Histopathology-Dr. S.R./Dr.

AD TINDHILASTOMIA

S. S. DEW UNIT V R.140

Chair No.

Patient No. 142 B

Gender

Age

अनुयाय व दिन
Section and Day
मंगलवार व बुधवार
Tuesday & Friday

V

कमरा नंबर
Cabin No.



10/12/2023
142 B

कृष्ण-आई-डी. संख्या

UHID No.

आमारी एच. एस. कक्षा का एचक

Prof. M. S. Bajaj's Unit

रोगी का नाम Name of the Patient	पुरु/पुत्री/पत्नी S/D/W	लिंग Sex	उम्र Age	पता Address
दिनांक DATE	निदान DIAGNOSIS			
उपचार Treatment				
D of Admission 01 Dec 23 Ward 12 7:30				

कृपया इस कार्ड को सुरक्षित रखें तथा अस्पताल में दिखाने के समय हर वक्त साथ लायें।

Kindly keep this Card safely and bring it on your follow-up visits.

1. धूम्रपान निषेध 2. कूड़ा कब्रिस्त कैंबल कूड़ेदान में ही डालें 3. बुकिये नहीं
1. No Smoking 2. Use Dustbin 3. No Spitting

Parents
Summary

(87) VSM 8/2 < for tumor / calcification

→ Make not
responding

(PRC) 8/2 Dilate < P.T.O

Adv → LE MRI brain 4 orbit : Fat suppressed, axial,
sagittal, coronal 2mm cuts
involving optic nerve & periorbital
gland.

8/7/23 Urgent
#141) R & L clinic
appointment
(Unit II)
w/ 9/10/23
Sun 9/10/23
Sun 9/10/23
Sun 9/10/23

4/10/2023

No extraocular
ON ch in (LE)

No Medial tumor

(P) - wall 1.2(h)

Tumor dense 1.8(b) x 1.8

containing ONH & Macula

exophytic

→ RD

Parents
Summary



(Re)
wall

Multifocal
GCPD RO 7/10

Adv on
20/10/2023
2-10-23
2-10-23

नेत्र ईश्वरीय सर्वश्रेष्ठ उपहार है जिनका मनुष्य जीवन में दान करना परमश्रेष्ठ है।

इनकी पूर्ण रक्षा कीजिए ताकि ये आपकी रक्षा कर सकें। No V.S

Eyes are God's most precious gift to man kind and eye donation is the most noble deed.

Take full care of them so that they can take care of you.

→ Refd to Dr Samra ONH involved
Rx Rx Rx for chemotherapy / End of cycles

ब. रो. वि. कार्ड
O.P.D. Card

डॉ. राजेंद्र प्रसाद नेत्र विज्ञान केंद्र
अ-बा. आनु. रो., नई दिल्ली - 110029

Dr. Rajendra Prasad Centre for Ophthalmic Sciences
A.I.I.M.S., New Delhi-110029

कु-एच.आई.डी. संख्या

UHID No. 10755377



अनुपस्थित दिवस Section and Day मंगलवार व बुधवार Tuesday & Friday	V

कबजा नंबर
Cabin No.

अध्यापक एम. एस. बाजाज का एकक

Prof. M. S. Bajaj's Unit

रोगी का नाम Name of the Patient	पुरु/पुत्री/पत्नी S/D/W	लिंग Sex	आयु Age	पता Address
Rudransh		M	27	

दिनांक DATE	निदान DIAGNOSIS
20/11/2023	B/L RB (FAMILIAL)

उपचार Treatment

(L) GpE
(R) Multifocal GpB
Non-Macular

RB - EUA

-EUA done by Dr. V. Dr. Suman

Diagnosis: **RE**
LE

- Date of Enucleation —

HRF +/—

-No. of Chemo Cycles **(2)**

-Last Chemo on 4/11/23

-EBRT /IAC/ Intravitreal —

-Last EUA —

TTT/ —

कृपया इस कार्ड को सुरक्षित रखें तथा अस्पताल में दिखाने के समय हर वक्त साथ लाएं।

Kindly keep this Card safely and bring it on your follow-up visits.

- धूम्रपान निषेध 1. No Smoking
- कूड़ा कबाड़ केवल कूड़ेदान में ही डालें 2. Use Dustbin
- भुंकिये नहीं 3. No Spitting

दिनांक - Date

उपचार - Treatment

Wet Exam to EB Trilateral CS and cranial involvement

22/11/23

10:00 am

(5)



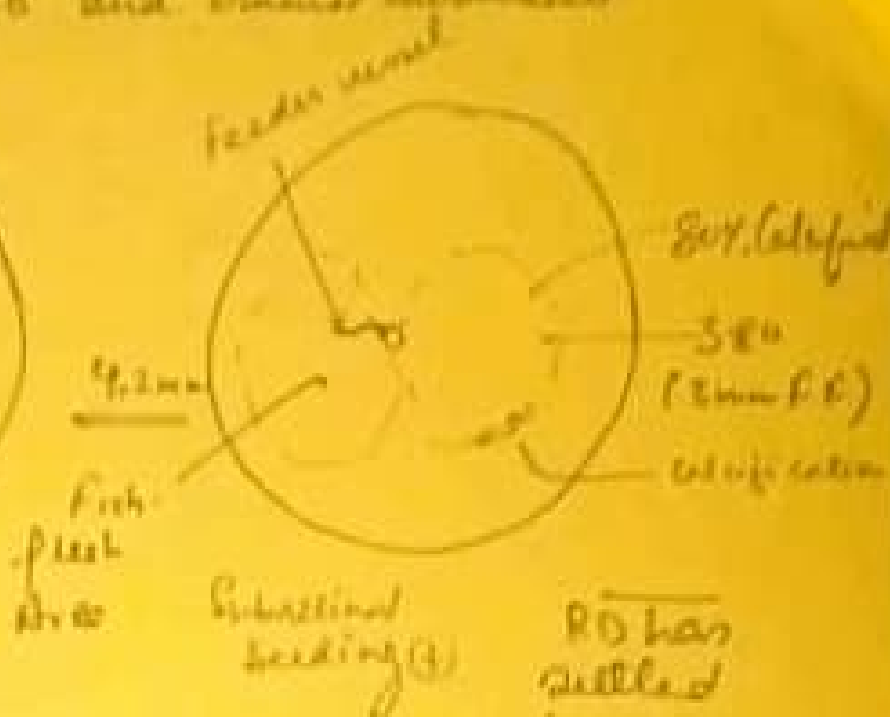

② TTT done Cutting laser 410 mW
 dose for Maximal lesion duration 5000ms
 Repeat Interval 50ms
 Power 10 Spots 55 (5.5 mm)
 2 more cycles of chemo to be taken

PLAN: Continue to complete 6 cycles of chemo Rx

TTT (ICG 2.4)

⑩ - tumor chemo & bulging CHH

May need Enac / ZAC

Remember!

नेत्र ईश्वरीय सर्वमोष्ठ उपहार है जिनका मनुष्य जीवन में दान करना परममोष्ठ है।

इसकी पूर्ण रक्षा कीजिए ताकि ये आपकी रक्षा कर सकें।

Eyes are God's most precious gift to man kind and eye donation is the most noble deed.

Take full care of them so that they can take care of you.

ELD away 4.5Ks

Dr. Gaur

11/11/2023
 Anand
 8 PM

दिनांक - Date

उपहार - Treatment

Parents security

Presby

MRO

- Well defined tabulated left intracranial
enhancing cephalic mass associated
EAD (+)

(+) Humer

Gale

No eye involvement

Mon/Hsa - Refer to Dr Samra ^{MD} ~~Refuse~~

for chemotherapy

- EAD post surgery of wound

नेत्र इंसुवरीय सर्वश्रेष्ठ उपहार है जिनका मनुष्य जीवन में दान करना परमश्रेष्ठ है।

इनकी पूर्ण रक्षा कीजिए ताकि ये आपकी रक्षा कर सकें।

Eyes are God's most precious gift to man kind and eye donation is the most noble deed.

Take full care of them so that they can take care of you.



Sample Details : E091024640

Test Name	Result	Comment	Normal Range
CBC			
Hemoglobin	9.900 g/dL		• 13 - 17 g/dL
Hematocrit	32.9472 %		• 40 - 50 %
RBC Count	4.650 $10^6/\mu\text{L}$		• 4.3 - 5.5 $10^6/\mu\text{L}$
WBC Count	9.910 $10^3/\mu\text{L}$		• 4 - 10 $10^3/\mu\text{L}$
Platelet Count	282 $10^3/\mu\text{L}$		• 150 - 400 $10^3/\mu\text{L}$
MCV	70.460 fL		• 83 - 101 fL
MCH	21.518 pg		• 27 - 32 pg
MCHC	30.6881 g/dL		• 31.5 - 34.5 g/dL
RDW	18.700 %		• 11.6 - 13 %
DLC			
Neutrophils	70.500 %		• 40 - 80 %
Lymphocytes	54.000 %		• 20 - 40 %
Eosinophils	6.200 %		• 0 - 7 %
Monocytes	3.700 %		• 3 - 11 %
Basophils	6.500 %		• 0 - 2 %
Neutrophils + Abs	1.02865 $10^3/\mu\text{L}$		• 2 - 7 $10^3/\mu\text{L}$
Lymphocytes + Abs	5.42178 $10^3/\mu\text{L}$		• 1 - 3 $10^3/\mu\text{L}$
Eosinophils + Abs	0.61566 $10^3/\mu\text{L}$		• 0.02 - 0.5 $10^3/\mu\text{L}$
Monocytes + Abs	0.36741 $10^3/\mu\text{L}$		• 0.2 - 1.1 $10^3/\mu\text{L}$
Basophils + Abs	0.04665 $10^3/\mu\text{L}$		• 0 - 0.1 $10^3/\mu\text{L}$

Over All Comments:

Authorized Signatories

Summary of the
conclusions



डा. बी. आर. अम्बेडकर संस्थान रोटरी कैंसर अस्पताल
Dr. B.R. Ambekar Institute Rotary Cancer Hospital
अ.ः

IAL

OPR-6

एकक/Unit

विभाग/Dept.

नाम/Name

अस्पताल IRCH No. 305778

Clinic Paediatric Medical Oncology Clinic

Deptt. MEDICAL ONCOLOGY

General

नाम रुदनश शुक्ल

Name RUDANSH SHUKAL

S/O- AMAN SHUKAL

DR. B.R.A. IRCH, AIIMS, NEW DELHI

Reg. Date-09/10/2023

Clinic No. 2023/6942



UHID-107048717

Sex/Age M/2Y

Room 5 (Shift Morning)

REMISES

gn. No.

जन्म तिथि/Date of Birth

निदान/Diagnosis

B/L RB (L > R)

दिनांक/Date

उपचार/Treatment

09 OCT 2023

Ht =
Wt = 10.1 kg

→ CBC, RFT, UFT

Viral markers

R/U on 19/10/23 = reports

su

अंगदान-जीवन का बहुमूल्य उपहार/ORGAN DONATION - A GIFT OF LIFE

O.R.B.O., AIIMS, 26588360, 26593444, www.orbo.org Helpline - 1060 (24 hrs service)

बाहर से आने वाले रोगियों के लिए धर्मशाला की सुविधा उपलब्ध है/Dharamshala facility is available for outstation patients



अखिल भारतीय आयुर्विज्ञान संस्थान, नई दिल्ली
ALL INDIA INSTITUTE OF MEDICAL SCIENCES, NEW DELHI
NATIONAL CANCER INSTITUTE

UID	10700717	Sex	Male
Patient Name :	Mr. RUDANSH SHUKAL	Sample Received Date	04/10/2023 07:24 PM
Age :	2 years 6 days	Department	OPD, NCI (Newborn)
Unit Name :	Unit 1	Unit Incharge	
Lab Name :	NCI CHILD LAB	Lab Sub Centre	
Reg Date :	01/10/2023 09:44 AM	Sample Collection Date	04/10/2023 07:24 PM
Report Generated Date:	04/10/2023 07:32 pm	Dept / Hk / Sec	102774
Recommended By:	Dr. Anshul Singh	Lab Reference No.	740

Sample Details : 5091023619

Report

Test Name	Result	Comment	Normal Range
CD4Ag	20.10 Index		> 1 Index Reactive < 1 Index Non-reactive
CD4 T2 Ag Ab Combo	0.115 Index		> 1 Index Reactive < 1 Index Non-reactive
CD8 IgG	<0.02 Index		< 0.8 Index Reactivity Index > 1 Increasing Index
<u>LEL</u>			
SERUM BILIRUBIN	0.00 mg/dL		0.2 - 1.2 mg/dL
SERUM ALBUMIN	0.00 mg/dL		< 0.1 mg/dL
SERUM CREATININ	0.2 mg/dL		< 0.9 mg/dL
SERUM ALT	< 1 U/L		10 - 49 U/L
SERUM AST	24 U/L		< 34 U/L
SERUM PROTEIN	< 300 g/dL		6.2 - 8.2 g/dL
ALKALINE PHOSPHATASE	246 U/L		46 - 126 U/L
SERUM UREA	24		2.5 - 7.4 g/dL
Serum Creatinine	1.07mg/dL		0.2 - 1.2 mg/dL
Serum Glucose	1.500 g/dL		0.2 - 1.0 g/dL
Glucose (Random) (Fasting)	0		< 75 U/L

REI

Serum	25.700 mg/dL		< 50 mg/dL
CHOLESTEROL	0.110 mg/dL		0.7 - 1.1 mg/dL
TRIGLYCERIDE	10.000 mg/dL		0.7 - 10.4 mg/dL
PHOSPHOLIPIDS	2.200 mg/dL		2.4 - 5.1 mg/dL
SERUM VITAMIN	128 nmol/L		132 - 146 nmol/L
VITAMIN B12	4100 nmol/L		2.5 - 5.5 nmol/L
VITAMIN D (25-OH)	105 nmol/L		89 - 109 nmol/L
Folate	< 200 mg/dL		3.5 - 9.2 mg/dL

Over All Comment

7315475107

धर्मदे

ब. रो. वि. कार्ड

V RB-317/23

R. P. Centre (Eye Centre)

2023

अनुभाग व दिन

1 and Day

व शुक्रवार
& Friday

V

कमरा नंबर
Cabin No.

UHID: 107048717

Dept No 20230050129750

RUDANSH SHUKAL 2Y/M

S/O: AMAN SHUKAL

Date: 03/10/2023

RPC OPD-Dr. SWATI
PHULJHELE

Unit: V

TUE, FRI

Room No.: 33

Address: MANGAL GANJ KHIRI, UTTAR PRADESH, INDIA



कक

पता
Address

Name of the patient

DOB

Sex

Age

दिनांक
DATE

निदान
DIAGNOSIS

N. B/L RB. / (L) (R)

उपचार Treatment (Familial)

VA (Perishes oclusion to R/E
Follows high objects
wim R/E

10P (big normal
big low
No - SI

BH

- FT delivery
- Nrd (homo delivery)
- No h/o 1 cu day
- No h/o 2 cu day
- No h/o 3 cu day
- No h/o 4 cu day
- No h/o 5 cu day
- No h/o 6 cu day
- No h/o 7 cu day
- No h/o 8 cu day
- No h/o 9 cu day
- No h/o 10 cu day
- No h/o 11 cu day
- No h/o 12 cu day
- No h/o 13 cu day
- No h/o 14 cu day
- No h/o 15 cu day
- No h/o 16 cu day
- No h/o 17 cu day
- No h/o 18 cu day
- No h/o 19 cu day
- No h/o 20 cu day
- No h/o 21 cu day
- No h/o 22 cu day
- No h/o 23 cu day
- No h/o 24 cu day
- No h/o 25 cu day
- No h/o 26 cu day
- No h/o 27 cu day
- No h/o 28 cu day
- No h/o 29 cu day
- No h/o 30 cu day
- No h/o 31 cu day
- No h/o 32 cu day
- No h/o 33 cu day
- No h/o 34 cu day
- No h/o 35 cu day
- No h/o 36 cu day
- No h/o 37 cu day
- No h/o 38 cu day
- No h/o 39 cu day
- No h/o 40 cu day
- No h/o 41 cu day
- No h/o 42 cu day
- No h/o 43 cu day
- No h/o 44 cu day
- No h/o 45 cu day
- No h/o 46 cu day
- No h/o 47 cu day
- No h/o 48 cu day
- No h/o 49 cu day
- No h/o 50 cu day
- No h/o 51 cu day
- No h/o 52 cu day
- No h/o 53 cu day
- No h/o 54 cu day
- No h/o 55 cu day
- No h/o 56 cu day
- No h/o 57 cu day
- No h/o 58 cu day
- No h/o 59 cu day
- No h/o 60 cu day
- No h/o 61 cu day
- No h/o 62 cu day
- No h/o 63 cu day
- No h/o 64 cu day
- No h/o 65 cu day
- No h/o 66 cu day
- No h/o 67 cu day
- No h/o 68 cu day
- No h/o 69 cu day
- No h/o 70 cu day
- No h/o 71 cu day
- No h/o 72 cu day
- No h/o 73 cu day
- No h/o 74 cu day
- No h/o 75 cu day
- No h/o 76 cu day
- No h/o 77 cu day
- No h/o 78 cu day
- No h/o 79 cu day
- No h/o 80 cu day
- No h/o 81 cu day
- No h/o 82 cu day
- No h/o 83 cu day
- No h/o 84 cu day
- No h/o 85 cu day
- No h/o 86 cu day
- No h/o 87 cu day
- No h/o 88 cu day
- No h/o 89 cu day
- No h/o 90 cu day
- No h/o 91 cu day
- No h/o 92 cu day
- No h/o 93 cu day
- No h/o 94 cu day
- No h/o 95 cu day
- No h/o 96 cu day
- No h/o 97 cu day
- No h/o 98 cu day
- No h/o 99 cu day
- No h/o 100 cu day

→ AS appears
normal on DO
exam
(No white reflex on
undilated DO.)

ELC: ↓ size of L/E since 6 months
White reflex. in R/E at night
x 2-3 months

AS. H/O cataract

Phthisical eye

कृपया इस कार्ड को सुरक्षित रखें तथा अस्पताल में दिखाने के समय हर वक्त साथ लायें।

Kindly keep this Card safely and bring it on your follow-up visits.

1. धूम्रपान निषेध
2. कूड़ा कर्कट केवल कूड़ेदान में ही डालें
3. थूकिये नहीं
1. No Smoking
2. Use Dustbin
3. No Spitting

दिनांक - Date

उपचार - Treatment

→ Intra ocular tumor + vit
→ Sup to disc → touching disc
FR + vit
→ Photocoag. (macula spared)

PRC

R/E Dilate

FR + vit

→ Photocoag. (macula spared)

↓ likely
~ RB

↓ family hist
+ vit.

(27)

With L/E → Photo not responding

Grp B



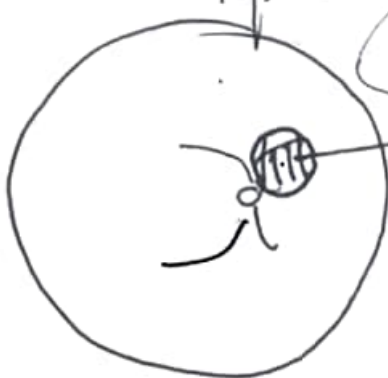

6.29(4)

8.45(13)

3-1-2

Parent
Screening

Adia

LE MRI Brain & Orbit : Fat suppressed, axial
sagittal, coronal 2mm
- 4/10/2023
No extra ocular (CN) involvement - optic nerve &
hypophyseal gland.

#7) Vignesh RB
clinic

To confirm Fundus.
MRI

(L) Grp E

(R) Grp B

own
Mafin
inv

Outp
to Dr

Plan

chemo Reduction
for (R) 2 cycles
+ 1/4 total vit
+ 1/4 total vit

Sameer
Bakshi

Man for

ईश्वरीय सर्वश्रेष्ठ उपहार है जिनका मनुष्य जीवन में दान करना परमश्रेष्ठ है।
इनकी पूर्ण रक्षा कीजिए ताकि ये आपकी रक्षा कर सकें।

Eyes are God's most precious gift to man kind and eye donation is the most noble deed.

Take full care of them so that they can take care of you.

Register

for Sameer Bakshi

Dr. Deepan

10/11/23

EVA
20/11/2023
R. No-62
P. 10 AM

ब. रो. वि. कार्ड
O.P.D. Card

डा. राजेन्द्र प्रसाद नेत्र विज्ञान केन्द्र
अ. भा. आयु. सं., नई दिल्ली - 110029

Dr. Rajendra Prasad Centre for Ophthalmic Sciences
A.I.I.M.S., New Delhi-110029

यू.एच.आई.डी. संख्या
UHID No. 107048717

आचार्य एम. एस. बजाज का एकक
Prof. M. S. Bajaj's Unit

दृष्टि

नेत्र अमृत्यु उपहार है
जो आप ही दे सकते हैं

अनुभाग व दिन
Section and Day
मंगलवार व शुक्रवार
Tuesday & Friday

V

कमरा नंबर
Cabin No.

रोगी का नाम Name of the Patient	पुत्र/पुत्री/पत्नी S/D/W	लिंग Sex	आयु Age	पता Address
Rudansh Shukla		m	24	

दिनांक DATE	निदान DIAGNOSIS
----------------	--------------------

उपचार Treatment

05/10/23

CLSB & Preg Rachna Muel & RB
② 4p B [on maw] ① 4p RB
Familial ble RB

Mlo ① Orbital cellulitis ②

USG ② - 8.46 x 6.29 mm mass in Intercan
(HLL)
Calcification ② ①

① Intracran mass in Calcar ②

कृपया इस कार्ड को सुरक्षित रखें तथा अस्पताल में दिखाने के समय हर वक्त साथ लायें।

Kindly keep this Card safely and bring it on your follow-up visits.

- धूम्रपान निषेध 1. No Smoking
- कूड़ा कर्कट केवल कूड़ेदान में ही डालें 2. Use Dustbin
- थूकिये नहीं 3. No Spitting

उपचार - Treatment

(87) VSH B12 < for tumor / calcification

→ Probs not responding

& Dilate C.P.T.O

MRI Brain & orbit : Fat suppressed, axial, sagittal, coronal 2mm cuts involving optic nerve & pineal gland.

Urgent
RB clinic
appointment
(mid IV)

सर्वश्रेष्ठ उपहार है जिनका मनुष्य जीवन में दान करना परमश्रेष्ठ है।

उनकी पूर्ण रक्षा कीजिए ताकि ये आपकी रक्षा कर सकें।

precious gift to man kind and eye donation is the most noble deed.
full care of them so that they can take care of you.



LABORATORY ONCOLOGY UNIT, Dr B.R.A. IRCH, AIIMS, New Delhi & NCI-JHAJJAR, AIIMS

Routine Investigations

DR. B.R.A. IRCH, AIIMS, NEW DELHI

IRCH No. 305778

Clinic Paediatric Medical Oncology Clinic

Deptt. MEDICAL ONCOLOGY

General

नाम रुदनश शुक्ल

Name RUDANSH SHUKAL

S/O- AMAN SHUKAL

Reg. Date-09/10/2023

Clinic No. 2023/6942



UHID-107048717

Sex/Age M/2Y

Room 5 (Shift Morning)

• Clinical Diagnosis:

• Clinical Details:

B/L RB

• Payment status:

✓ Paying

EHS (No :)

Exempted by (Sign and Stamp)

Investigation Requested

Parameters	Cost	Parameters	Cost	Parameters	Cost	Parameters	Cost
✓ CBC+DLC	Free	Total Bilirubin	Free	FSH	Free	✓ HIV	Free
CBC+DLC+ Reticulocyte	Free	Direct Bilirubin	Free	LH	Free	✓ HBsAg	Free
PT	Free	SGPT/ALT	Free	Estradiol	Free	✓ HCV	Free
INR	Free	SGOT/AST	Free	Progesterone	Free	IgG	Free
APTT	Free	Total protein	Free	Cortisol	Free	IgA	Free
TT	Free	Albumin	Free	Vitamin D	Free	IgM	Free
D Dimer	Free	Alkaline Phosphatase	Free	Testosterone	Free	AFP	Free
Fibrinogen	Free	GGT	Free	TSH	Free	CA125	500
Glucose R	Free	Amylase	Free	FT3	Free	CA19.9	Free
Glucose F	Free	Lipase	Free	FT4	Free	CEA	Free
Glucose PP	Free	Magnesium	Free	T3	Free	PSA	Free
GTT-50g Glucose	Free	Cholesterol	Free	T4	Free	Free PSA	Free
GTT-75g Glucose	Free	Triglyceride		Vitamin B12	Free	β-HCG	Free
GTT-100g Glucose	Free	VLDL		Folate	Free	HbA1c	Free
Urea	Free	LDL		Homocysteine	Free	Requesting Doctor Name Sign Seal	
Creatinine	Free	HDL		Iron	Free		
Uric Acid	Free	LDH		Transferrin	Free		
Calcium	Free	CRP	Free	Ferritin	Free		
Phosphorus	Free	IL-6	Free	TIBC	Free		
Sodium	Free	Procalcitonin	1350	Troponin	Free		
Potassium	Free	Prolactin	Free	CK-NAC	Free		
Chloride	Free	PTH	Free	CK MB	Free		

Remarks:

Patient Name: MASTER RUDANSH SHUKLA	Center Name: A S HEALTH SQUARE
Age / Sex: 2 Y / M	Referred By: AIIMS
Patient ID: 46522	Date: 04/10/2023

CEMRI BRAIN WITH ORBIT

MR IMAGING OF BILATERAL ORBITAL REGION WAS PERFORMED ON A 1.5 T MR SYSTEM USING STIR, T1W AND T2W SECTIONS IN AXIAL AND CORONAL PLANES AND CORRELATED WITH T2W SAGITTAL OBLIQUE IMAGES. ADDITIONAL, AXIAL T2 & FLAIR IMAGES OF BRAIN WERE OBTAINED. THE POST CONTRAST STUDY WAS PERFORMED AFTER I.V. INJECTION OF GADOLINIUM.

ORBIT:

Well defined polypoidal lesion is seen in right eyeball measuring approx 7.5 x 6.9 mm in supero-nasal quadrant. No periarticular extension is seen. No hemorrhage / calcification is seen.

Left eyeball is shrunken with total retinal detachment with subretinal & vitreous hemorrhage.

T2W hypointensity solid lesion with no enhancement is seen in left eyeball (8.2 x 7.3 mm).

Left optic nerve is atrophic.

Right optic nerve shows normal signal intensity and contours.

Extra-ocular muscles, intraconal and extraconal spaces show normal MR morphology with no evidence of any obvious focal signal alteration or collection apparent at present on the available MR images.

Retro-ocular space and fat planes are preserved. Optic chiasma appears normal in contours and signal intensity.

BRAIN:

Cerebral parenchyma show normal MR morphology with maintained grey-white matter differentiation. No focal lesion is seen. No midline shift seen. Corpus callosum is normal. No evidence of restricted diffusion noted.

The basal ganglia, thalami and internal capsules appear normal.

The mid-brain, pons and medulla appear normal. The cerebellum appears normal.

(A Unit of Superb Imaging)

H-1A, Main Market Road, Hauz Khas, New Delhi-110016

Website : myhealthsquare.com * E-mail : info@myhealthsquare.com

For Appointments Please Call Ph.: 011-45317777, 011-45317716

Patient Name: MASTER RUDANSH SHUKLA	Center Name: A S HEALTH SQUARE
Age / Sex: 2 Y / M	Referred By: AIIMS
Patient ID: 46522	Date: 04/10/2023

CEMRI BRAIN WITH ORBIT

MR IMAGING OF BILATERAL ORBITAL REGION WAS PERFORMED ON A 1.5 T MR SYSTEM USING STIR, T1W AND T2W SECTIONS IN AXIAL AND CORONAL PLANES AND CORRELATED WITH T2W SAGITTAL OBLIQUE IMAGES. ADDITIONAL, AXIAL T2 & FLAIR IMAGES OF BRAIN WERE OBTAINED. THE POST CONTRAST STUDY WAS PERFORMED AFTER I.V. INJECTION OF GADOLINIUM.

The ventricular system appears normal. The sulci, fissures & basal cisterns appear normal.

The pituitary gland and bilateral parasellar regions appear normal.

IMPRESSION: MR findings reveal

- Well defined polypoidal lesion in right eyeball in supero-nasal quadrant – small retinoblastoma.
- Shrunken left eyeball with total retinal detachment with subretinal & vitreous hemorrhage.
- Altered signal intensity solid lesion with no enhancement in left eyeball.

Please correlate clinically.


Dr. SANDEEP DUA
HOD Radiology
MBBS, MD

The above report is a professional opinion and needs to be correlated with clinical history and other relevant investigation for final diagnosis. If in case results are alarming or unexpected may be due to typographic errors, hence please contact within 7 days. (K)



Thyro Path Care Pvt. Ltd.

REPORT

Date 04/10/2023

Name Mr. RUDRKSH

Ref. By

Srl No. 13

Age

Patient Id 2310040013

Sex M

Test Name

Value

Unit

Normal Value

SERUM CREATININE

BIOCHEMISTRY

0.70

mg%

0.7 - 1.2

**** End Of Report ****



Dr. ASHWIN
MBBS, MD
CONSULTANT PATHOLOGIST

