



Prof. Dr. ...



Op E EORR (2) eye

Appointment Date 9/11/24 Time 7:30 am

Patient / Diagnosis

Date 18/12/2023

Wt: 11.6kg
Ht: 90cm

Treatment

Adv. CH 1 VEC - Daycare

Sy. Emzet 2mg IV D₁

Sy. Dose 2mg IV D₁

Cap Apreap 80mg D₁ - D₂

Sy. Pantac 25mg IV D₁

Sy. VR 0.6mg IV D₁ only

Sy. Carboplatin 90mg IV 50/60 minutes D₂

Sy. VP-16 110mg IV 50/60 minutes D₁

Post Chemo:

Tab Emzet 2mg OD (do not)

Tab Dose 2mg OD

Tab Pantac 150mg - 1/2 tab OD

Follow up on 4/1/2024 c onc/PRN

DAYCARE 12/3
19/12/23 4:30
Appointment Date Time

MEDICAL ONCOLOGY,
Dr B.R.A. IRCH, AIIMS

अंगदान-जीवन का बहुमूल्य उपहार/ORGAN DONATION - A GIFT OF LIFE

O.R.B.O., AIIMS, 26588360, 26593444, www.orbo.org Helpline - 1060 (24 hrs service)

बाहर से आने वाले रोगियों के लिए धर्मशाला की सुविधा उपलब्ध है/Dharamshala facility is available for patients



04/01/2024

Cell 2 VEC as overlay → 09/01/2022

F/u 25/01/2024 T CBC/4FT/2FT

$W = 91 \text{ N}$
 $W = 11.2 \text{ kg}$



Autarky, New South Wales
Official website: www.autarky.com.au

ब० रो० वि० कार्ड
O.P.D. Card

डा० राजेन्द्र प्रसाद नेत्र विज्ञान केन्द्र
अ० भा० आयु० सं०, नई दिल्ली - 110029

Dr. Rajendra Prasad Centre for Ophthalmic Sciences
A.I.I.M.S., New Delhi-110029

यू०एच०आई०डी० संख्या
UHID No.



अनुभाग व दिन Section and Day मंगलवार व शुक्रवार Tuesday & Friday	V
---	---

कमरा नंबर
Cabin No.

आचार्य एम. एस. बजाज का एकक
Prof. M. S. Bajaj's Unit

रोगी का नाम Name of the Patient	पुत्र/पुत्री/पत्नी S/D/W	लिंग Sex	आयु Age	पता Address
------------------------------------	-----------------------------	-------------	------------	----------------

दिनांक DATE	निदान DIAGNOSIS
----------------	--------------------

19/2/24

उपचार Treatment

RB - EUA 2nd EUA

- EUA done by Dr. Shalish

Diagnosis : RE
LE

- Date of Enucleation -

HRF +/-

- No. of Chemo Cycles **(3)**

- Last Chemo on **13 Feb 2024**

- EBRT / ACI Intravitreal

- Last EUA - **8/1/24**

TTT/

कृपया इस कार्ड को सुरक्षित रखें तथा अस्पताल में दिखाने के समय हर वक्त साथ लायें।

Kindly keep this Card safely and bring it on your follow-up visits.

- | | | |
|-------------------|---|----------------|
| 1. धूम्रपान निषेध | 2. कूड़ा कर्कट केवल कूड़ेदान में ही डालें | 3. थूकिये नहीं |
| 1. No Smoking | 2. Use Dustbin | 3. No Spitting |

OD

OS

Ant seg. wml
Cornea, lens clear

phthivical eye

Glaucoma

Disc, Macula wml

SR Remnant

C Periphauglaxfina (exam - normal)

4u

4u

Refraction 000 in 1st week of March 14 (Ophthalmologist)

At CMRI Brain toshra to neuro & Film

in 142 next Tuesday (29/feb/25)

+

38B

Dr Angku
for BOA

नेत्र ईश्वरीय सर्वश्रेष्ठ उपहार है जिनका मनुष्य जीवन में दान करना परमश्रेष्ठ है।

इनकी पूर्ण रक्षा कीजिए ताकि ये आपकी रक्षा कर सकें।

Eyes are God's most precious gift to man kind and eye donation is the most noble deed.

Take full care of them so that they can take care of you.



अखिल भारतीय आयुर्विज्ञान संस्थान, नई दिल्ली-110029
ALL INDIA INSTITUTE OF MEDICAL SCIENCES, NEW DELHI -110029
आयुर्विज्ञान विभाग

(DEPT. OF EMERGENCY MEDICINE)

प्राप्ति DATE: 17/02/2024

(REVISIT)



UHID No:107140832

समय TIME: 07:54:46 AM

NON-MLC

प्राप्त नाम: MR MOHD TAMOOR ALI

उम्र AGE: 3 years 3 months 1 days

लिंग/SEX: M

S/O: MOHD WASIM ISHA PRAVEEN

पता ADDRESS: पता संख्या II NO.

BADANA VADA A=MADHU
PUR DEOGHAR

गाँव / मुकदमा STREET/MOH:

समय/प्राप्ति CITY/BLOCK:

पिन PIN:

राज्य STATE:

JHARKHAND

समय Location:

Paediatrics Emergency

द्वारा BROUGHT BY: Relative

Criticality: Red / Yellow / Green

Triage: Responsive/
Unresponsive

HR

/min

BP

mmHg RR

/min

spO₂

%

Shifted to Paeds/ Main/ New Emergency

Flak

Group E

COEB

eye

med

o geo

received

C# 3 vec

Presenting Complaints

13/2/24

o c/o fever x 2d, max upto 102°F,

o oral medication

o c/o cough x 1d, non productive

o no fast breathing / vomiting / loose stools /

oral ulcers.

Primary Assessment (ABCDE): Assessment Pentagon

Airway

Open & stable ☒ Yes ☐ No
If No.....

Breathing: RR 38/min

Efforts: Normal/Poor/increased

Auscultation:

Pericard:

Normal/poor/Differential

Added sounds:

None/Stridor/Wheeze/Crackles

SpO₂ on Room air 93%

9/2/24 ↓ RA

9330

Circulation

HR 140/min

CFT <3 secs.

BP.....mmHg

Peripheral pulse: Poor/Good

Central pulse: Poor/Good

Skin temp: Warm/cool

Others

Disability

GCS.....15/15

Pupil size...../min

Pupillary Reactions.....

Motor activity:

Normal &

Symmetrical/Asymmetrical/

Posturing/Flaccidity/Seizure

Blood Sugar.....mg/dl

Exposure:

Temp.....103°F

Colour: Normal/pallor/cyanosis

/mottled

Any other skin lesions.....

Diagnosis

CBC

UBG

Blood c/s

FT/RT

Imp: COEB/Impending FN.

PCM

110mg

in

stat

F/B

piptaz

11gm in

28hly.

04/01/2024

C#2 VEC as overleaf → 09/01/2024

F/U 25/01/2024 E CBC/UF/KF

Ht=91cm
Wt=11.2kg

12/2/24

Adv.

- C#3 VEC - Repeat as overleaf (15/2)
- F/U - on 4/3/24 E CBC/UF/KF
- + (CEMRI Brain + orbit)

DAYCARE 12/3

Appointment Date 13/01/24 Time 7:30 AM

MEDICAL ONCOLOGY,
Dr. B. R. A. IRC

17/2/24

Syp Augmentin 5ml TDS
Syp Crocin 5ml sos x 5 days

T. Emzet 2mg sos

T. Larzal Junior 0 OD

Follow up in OPD on 4/3/24



U Ticket

श्री. आर. अम्बेडकर संस्थान रोटरी कैंसर अस्पताल
Barkar Institute Rotary Cancer Hospital
अस्पताल/A.I.I.M.S. HOSPITAL

OPR-6

Patient Department
PROHIBITED IN HOSPITAL PREMISES

IRCH No. J09J60
Chair Professor Medical Oncology Clinic
Dept. MEDICAL ONCOLOGY
General
Name MOHD YAMDOR ALI
ST-ARHID WASIM SHA PRAVEEN

Reg. Date: 08/01/2024
Clinic No. 70612023
UHID: 107140832
Sex/Age M/37
Room 3 (Self Attendant)

कृपया निम्न जानकारी दें/O.P.D. Regn. No. _____

Sex	Age	जन्म तिथि/Date of Birth

विद्यन/Diagnosis - ① EORD. - P/C#2NEC

दिनांक/Date

25/1/24

उपचार/Treatment

→ Had fever, now resolved.

Adv:

Ht = 91cm
Wt = 11.7kg

- (शुक्र - 15)
- ① Inj. GCSP 75mg s.c. OD X 3 days
 - ② Syf. Augmentin 4.5ml PO TDS (3 बार) X 5 days

- ③ F/U - on 31/1/24 CBC

Sh. Chaudhary

DR. ARCHANA SASI MD
Senior Resident
Dept. of Medical Oncology
A.I.I.M.S. Hospital
New Delhi

31/1/24

Can go ahead to enucleation

Flu 12/2/24

Sh.
Dr. ARCHANA SASI MD
Senior Resident
Dept. of Medical Oncology
A.I.I.M.S. Hospital
New Delhi

अंगदान-जीवन का बहुमूल्य उपहार/ORGAN DONATION - A GIFT OF LIFE

O.R.B.O., AIIMS, 26588360, 26593444, www.orbo.org Helpline - 1060 (24 hrs service)

बाहर से आने वाले रोगियों के लिए धर्मशाला की सुविधा उपलब्ध है/Dharamshala facility is available for outstation patients

ur 10:45 am
0 Jul American 170mg in 924 only

o R/w reports

o med ops in to be informed

12:50 hr
temp 103.1

Dr. D. D. D. D. D.

04/01/2024

Cat# 2 VEC as overleaf → 09/01/2024

F/U 25/01/2024 E CBC/LFT/KFT

Ht=91cm
Wt=11.2kg

2/2/24

Adv.

- New Pt + ward daycase
- Cat# 3 VEC - Repeat as overleaf (15/2/24)
 - F/U - QM 4/3/24 E CBC/LFT/KFT
 - + (CEMRI Brain + orbit)

DAYCARE: 1/2/3

Appointment Date: 13/04/24 Time: 7:30 AM

MEDICAL ONCOLOGY,
D. B. R. A. INC.

St. John's Hospital & Health Centre
111 - 11200 Highway 1, Suite 100, Richmond, BC V6X 1A1
Tel: 604-276-1111
Fax: 604-276-1112
www.stjohnsbc.ca

Dr. [Signature]
Medical Oncologist
St. John's Hospital & Health Centre
111 - 11200 Highway 1, Suite 100, Richmond, BC V6X 1A1
Tel: 604-276-1111
Fax: 604-276-1112
www.stjohnsbc.ca

RAKSHAK TRUST

- 1.
- 2.
- 3.
- 4.
- 5.

cfo

Right eye SA occasionally since August 2023 which
mother noticed at night time when sleeping in
Left eye since November 2023 & the history follows
where went to Disha eye centre, Durgam Cheruvu, was
due to toll RA vasculopathy RB and was
moderately

step response to LD centre, gradually
the patient developed swelling &
diminution of vision in supra

• no ulc ocular yarn
• no up deviation of eye
↓
R. I. center of C1611/22) pressure to reduce,
swelling & further
↓
more down to 20 (R) Gp E PA i entrance
extension (orbital rule) 10-20
min

OTHER RELEVANT HISTORY

Legend: $\square$ = Unaffected male, $\circ$ = Affected female

mail for @anuclear
 • ~~PT~~ LSC @ noc place
 • CINA
 • No MONITORING
 • Immunisation at def
 • Receive chemotherapy VEC
 VEC 1 [19/12/13]
 VEC 2 [8/01/2014]

I Sol-888/24

26A/28A

डा० राजेन्द्र प्रसाद नेत्र विज्ञान केन्द्र
Dr. Rajendra Prasad Centre for Ophthalmic Sciences
A.I.I.M.S.

Ansari Nagar, New Delhi-110029

Consultant *Prof M. S. Bhat*

Sr. Resident *B. D. Datta*

Dr. N. K. Nigam
Jr. Resident

C.R. No.

O.P.D. No.

Sp. Clinic No.

Ward / Bed No.

140

DR. RAJENDRA PRASAD CENTRE FOR OPHTHALMIC SCIENCES	
UHLID/10714/1011	DATE: 19/02/2024 11:14:07 AM
CR No. 26A/28A/24	Ward Name: 1B
Name: MR NICHOL LAMDOOR ALI	Bed No. 140
Age: 33	Unit Discharge: Dr. M. S. Bhat
	Unit-V
	ACCOUNTS-23-7656/202324
ADMISSION: 19/02/2024	
PATIENT: 19/02/2024	
BIRTH: 19/02/2024	
MARRIAGE: 19/02/2024	

Age

Sex

Nationality

Family Income

Single / Married

Permanent Address

Occupation

D.O.A. Time

D.O.D. Time

Previous Admission / CR No.

Local Address

Admission-Routine / Emergency / EHS /

Tele No. *7004823178*

DIAGNOSIS

Primary

2nd

3rd

Code No.

Right Eye

1) *aqueous humor*
2)
3)

Left Eye

1)
2)
3)

Medical / Operation Treatment

Result : Cured / Relieved / Stationary / Failure

Photographs No.

Histopath Report No.

X-Ray No.

W.F. = 10 kg

SUMMARY

Admission Notes

Report on admission by Junior Resident based on history, physical findings and investigations indicating line of the treatment and differential diagnosis

High risk patient & IP

① extracranial invasion

② Massive choroidal involvement

③ Post laminar ON involvement

④ Necessary PB

⑤ Acute TM at cut end of ON

6 weeks adjuvant chem - AC invasion, mass on
Massive chorioid, sclera, ON by
LB

12 cycles + MPP { extracranial inv
ON cut end +ve

- scans not available
today

Signature

Date

Review notes by the Senior Resident

✓ does not follow light
follows object

① Group 2 PB (? KORB)

② WMR

Plan - ③ enucleation + P implant
+ GVA

Signature

Link

Date 9/12/21

PAST INVESTIGATION REPORTS

(4/11/23) → T₁ Isointense → E RD (hypointense)
 EEMM 0% T₂ hypointense

16x17mm intraocular

heterogeneous enhancing mass in VC

1st globe from on to 2nd eye

Get into Retrobulbar for 12mm
 calcification + - 7.15

3rd

Name of Investigation done in
 O.P.D. or outside

Details of Reports

18/11/23

well defined mass in retina
 in VC
 • No extraocular masses
 • T₁ hyperintense
 T₂ hypointense
 Gutter masses
 Scleral thickening.

Investigation done in the ward
 20/11/2023

Tc MDP → distant osteoblastic
 Skeletal mets

HbsAg
 HIV
 HCV } -ve

CSF → Gram stain
 BMT → NO BM infiltration

DR. RAJENDRA PRASAD
CENTRE FOR OPHTHALMIC SCIENCES
CH No. 10/14/15/16
NAME: NR MOH
TAMOOD ALI
Age: 17.10.2007
Date: 09-02-2024 12:59:37 AM
Patient Name: IB
Unit Discharge: Dr. M. S. Singh
Unit: V
ACCOUNTS-21-76991-202314
Barcode

Rajendra Prasad Centre for Ophthalmic Sciences
INDIA INSTITUTE OF MEDICAL SCIENCES
DEPARTMENT OF N.M.R.
CLINICAL MRI REQUISITION FORM

Date of Requisition

Ward / Bed No.

2. Screening Dept. Radio-diagnosis ☐ Neuro-Radiology ☐ Cardiac Radiology ☐
(Tick as appropriate)

3. रोगी का नाम / Patient's Name Tamoor M आयु / Age _____ लिंग / Sex _____
(साफ अक्षरों में / In Block letters)

जन्म तिथि / Date of Birth : दिन / Day _____ माह / Month _____ वर्ष / Year _____ वजन / Weight _____ कि. ग्रा. / Kg _____

4. General Patient Condition (Tick as appropriate)
(i) Critical and with life support (ii) Ill but without life support (iii) Ambulatory

5. Clinical Details : History :

Examinations:

CENTRAL Brain & Orbit Axial & coronal & sagittal sections in 2mm cuts passing through ON and pineal gland

Relevant Investigations:

Previous CT / MR / Other Reports / Studies
(with numbers, if any)

6. Clinical Diagnosis ① Group C AB (Gr. 1-2)

7. Exact Anatomical site for MRI

8. Special Instructions (Sedation, Allergy or other details which may facilitate a safe and informative study).

10. (a) Contrast Enhancement Required Yes _____ No _____

(b) Implant in Body (Tick as appropriate)

Cardiac Pacemaker _____ Aneurysmal clips _____ Cardiac Valve/Prosthesis _____

Metallic Implants _____ Sharpnel/Pellet _____ Others _____ None _____

हस्ताक्षर / Signature Dr. Muskan

नाम / Name Dr. Muskan

(साफ अक्षरों में / In Block letters)

पदनाम / Designation JR

LOCAL EXAMINATION	RIGHT	LEFT
EYE BALLS		
Size, Shape	app ear	Size & shape
Position	small	normal
Direction	rotated asymmetric	

Movements	Ⓟ	
Cover test		
Convergence		
EYE LIDS		
Position	Deep sup tennor bulbar Ⓟ	Ⓟ position
Palpebral aperture	pseudoptosis	no ptosis
Movements, Skin		incurves
Margins, Cilia		ectropion
Glands, Canthi		Entropion
DRAINAGE SYSTEM		
Puncta, Lac. Sac	Puncta apper to core	Puncta apper to gland
Lac. Gland	no reguler	No regularization
Nasal check up		
CONJUNCTIVA		
Discharge, congestion		No discharge
Follicles	Mild congestion	No congestion
Scars	Ⓟ	No follicles, no scars
Bulbar		None
Palpabral		Free
Fornices		None
Plica semilunaris		with
Caruncle		
F.B.		

- chemo cycles - VEC 1
VEC 2

19/12/2023

8/10/2023

[VCR
carboplatin
VCR]

planned for 3rd cycle on 29 but did not
undergo in vivo testing

Tc MDP Bone scan → distant osteoblastic skeletal mets

Hb ctg
HIV
HCV } -ve

CSF → C17/19 → ESF → traumatic. Significant at
BMA → NO BM infiltration

GENERAL PHYSICAL EXAMINATION

General Health *Good*

Oral hygiene *Good*

Bowels *normal*

Micturition *regular*

Sleep *uneventful*

Pulse /min

Resp. /min

B.P.

Temperature

Anaemia

Any other relevant findings

SYSTEMIC EXAMINATION (C.V.S., Resp. G.I. & C.N.S. system)

C.V.S. - S₁, S₂ heard, no murmur

Resp. - Bil. vesicular breath sounds

G.I. - Drowsy & not full

C.N.S. - No rxn

VISUAL ACUITY	DISTANCE		NEAR	
	Right	Left	Right	Left
Naked eye	<i>not felt</i>			
With glasses				
Power of glasses				
Refraction				

Remarks :

TREATMENT SHEET

Signature & Date _____

9/2/20

1. weight

2. PRC

PRC → 3. 25/26 cavity \. not finding
6/50 at Jier

4. written report sent

5. (P) USG → intraocular mass filling
the whole cavity

Ca²⁺ 8/10 10

RAKSHAK TRUST

DARK ROOM EXAMINATION	RIGHT EYE	LEFT EYE
Preliminary Examination		
Refraction Under Cycloplegic		
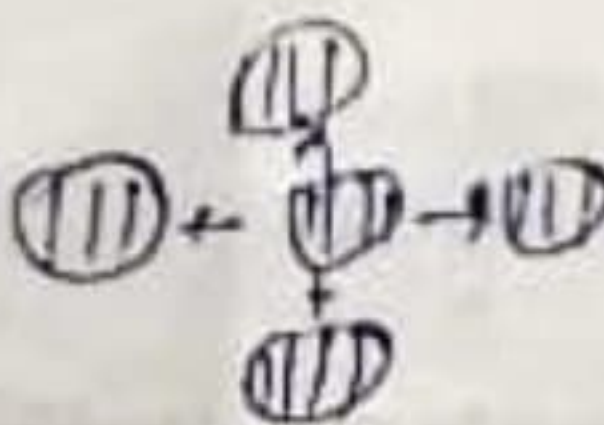

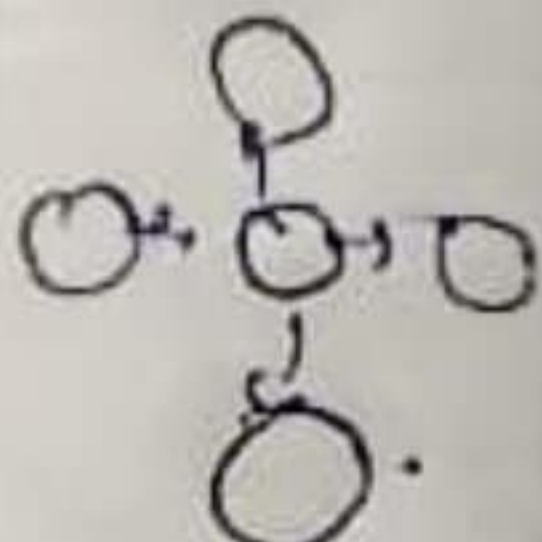

OPHTHALMOSCOPY (i) Distance Direct (ii) Direct Ophthalmoscopy Media Disc, Vessels A. V. Crossing Periphery Macula (iii) Indirect Ophthalmoscopy		





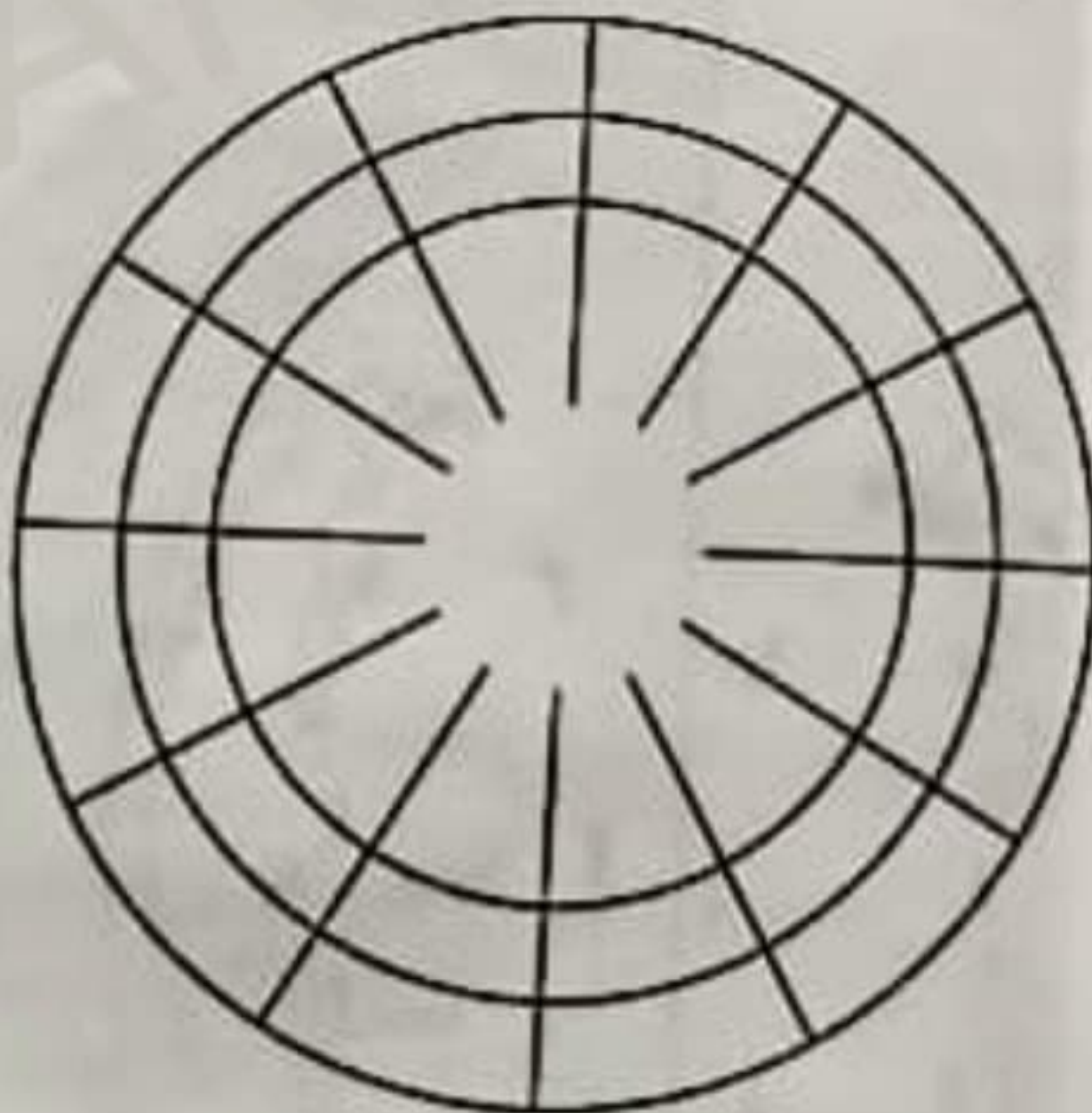

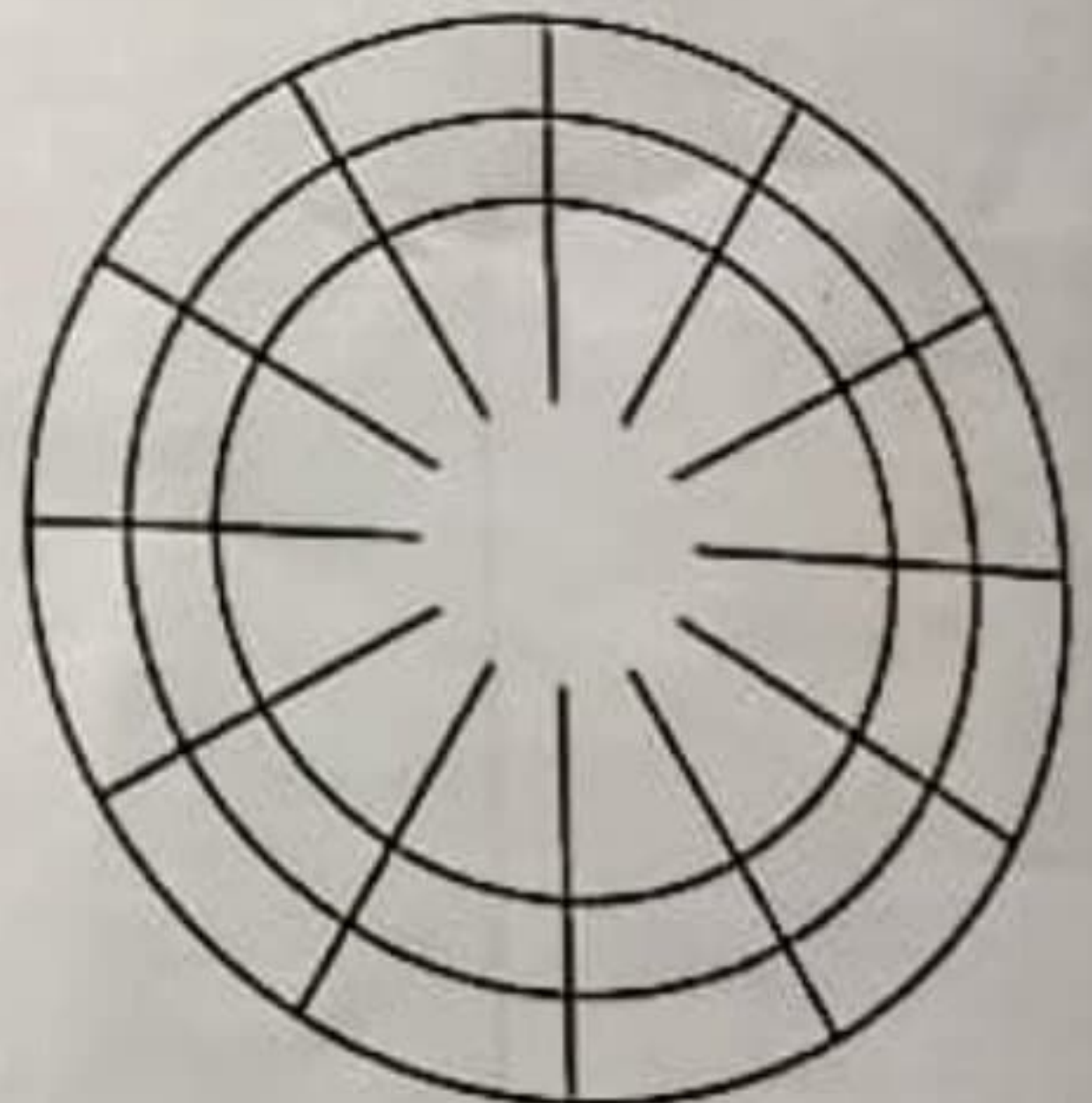

अखिल भारतीय आयुर्विज्ञान संस्थान, नई दिल्ली
ALL INDIA INSTITUTE OF MEDICAL SCIENCES, NEW DELHI
Department Of Lab Medicine (Emergency and Ward)

UHID:	107140832	Sex:	Male
Patient Name:	Mr MOHD TAMOOR ALI	Sample Received Date:	09/02/2024 10:59 PM
Age:	3 years 2 months 23 days	Department:	R. P. Centre (Eye Centre)
Unit Name:	Unit-V	Unit Incharge:	M.S. Bajaj
Lab Name:	Lab Medicine	Lab Sub Centre:	
Reg Date:	16/11/2023 09:42 AM	Sample Collection Date:	09/02/2024 06:16 PM
Report Generated Date:	09/02/2024 11:16 pm	Dept / IHCN No:	20230050148981
Recommended By:	Dr. Arun Pangrubs	Lab Reference No:	804

Sample Details : WC-0902240817

Report

Test Name	Result	Comment	Normal Range
Urea (Urease method)	12 mg/dL		• 15 - 45 mg/dL
Creatinine (Creatine amidino hydrolase, Enzymatic method)	0.2 mg/dL		• 0.66 - 1.25 mg/dL
Sodium (Potentiometric)	137 mmol/L		• 137 - 145 mmol/L
Potassium (Potentiometric)	5.2 mmol/L		• 3.5 - 5.1 mmol/L
Chloride (Potentiometric)	108 mmol/L		• 98 - 107 mmol/L
Total Bilirubin (Modified diazo method)	0.23 mg/dL		• 0 - 1 mg/dL
ALP	177 U/L		• 38 - 126 U/L • 144 - 327 U/L
Total protein (Biuret reaction)	7.8 gm/dl		• 6.3 - 8.2 gm/dl
Albumin (BCG Method)	4.2 gm/dl		• 3.5 - 5 gm/dl
LDH(pyruvate NADH method)	313 U/L		• 120 - 246 U/L
CKMB-activity (Immuno-inhibition, Enzymatic method)	38 IU/L		• 0 - 16 IU/L

Over All Comment :

Kindly correlate results clinically.

Authorized Signature
Dr. Shyam Prakash

Verified By
akhilshemercencych



प्रयोगशाला कायचिकित्सा विभाग
DEPARTMENT OF LABORATORY MEDICINE
रुधिर विज्ञान

Hematology

अखिल भारतीय आयुर्विज्ञान संस्थान, अंसारी नगर, नई दिल्ली-110029
All India Institute of Medical Sciences, Ansari Nagar, New Delhi-110029

UID:	107140832	Sex:	Male
Patient Name:	Mr MOHD TAMOOR ALI	Sample Received Date:	09/02/2024 09:11 PM
Age:	3 years 2 months 23 days	Department:	R. P. Centre (Eye Centre)
Unit Name:	Unit-V	Unit Incharge:	M.S. Bajaj
Lab Name:	Hematology	Lab Sub Centre:	Hematology (Ward)
Reg Date:	16/11/2023 09:42 AM	Sample Collection Date:	09/02/2024 06:16 PM
Report Generated Date:	10/02/2024 12:02 am	Dept / IRCH No:	20230050148981
Recommended By:	Dr. Arun Panigrahi	Lab Reference No:	666

Sample Details : HMW-0902240790

Report

Test Name	Result	Comment	Normal Range
HbSLS-photometry	8.4 g/dL		• 11 - 14 g/dL
HCT (DirectMeasure)	30.1 %		• 34 - 40 %
RBC COUNT (Impedance)	4.33 $10^6/\mu\text{L}$		• 4 - 5.2 $10^6/\mu\text{L}$
PLC (Fluo.flowcytometry)	9.33 $10^3/\mu\text{L}$		• 5 - 15 $10^3/\mu\text{L}$
PLATELET COUNT (Impedance)	675 $10^3/\mu\text{L}$		• 200 - 400 $10^3/\mu\text{L}$
MCV (Calculated)	69.5 fL		• 75 - 87 fL
MCH (Calculated)	19.4 pg		• 24 - 30 pg
MCHC (Calculated)	27.9 g/dL		• 31 - 37 g/dL
RDW CV (Calculated)	24.5 %		• 11.6 - 14 %
NEUTRO (Fluo.flowcytometry)	40.2 %		• 30 - 60 %
LYMPHO (Fluo.flowcytometry)	48.0 %		• 29 - 65 %
MONO (Fluo.flowcytometry)	11.0 %		• 2 - 10 %
EOSINO (Fluo.flowcytometry)	0.4 %		• 1 - 4 %
BASO (Fluo.flowcytometry)	0.4 %		• 0 - 1 %
NUCLEATED RBC	0.1		
ABSOLUTE NEUTROPHIL COUNT (Calculated)	3.74 $10^3/\mu\text{L}$		• 1.5 - 8 $10^3/\mu\text{L}$
ABSOLUTE LYMPHOCYTE COUNT (Calculated)	4.48 $10^3/\mu\text{L}$		• 6 - 9 $10^3/\mu\text{L}$
ABSOLUTE MONOCYTE COUNT (Calculated)	1.03 $10^3/\mu\text{L}$		• 0.2 - 1 $10^3/\mu\text{L}$
ABSOLUTE EOSINOPHIL COUNT (Calculated)	0.04 $10^3/\mu\text{L}$		• 0.1 - 1 $10^3/\mu\text{L}$
RDW CV (Calculated)	24.5 %		• 11.6 - 14 %
ABSOLUTE BASO COUNT (Calculated)	0.04 $10^3/\mu\text{L}$		• 0.02 - 0.1 $10^3/\mu\text{L}$

Over All Comment :

Microcytic Hypochromic Anemia with reactive thrombocytosis Suggested - 1. Reticulocyte count 2. Iron studies 3. Kindly correlate clinically

Authorized Signatory
Dr. Tushar Sehgal

Verified By
drhemapriya

Dr. Rajendra Prasad Centre for Ophthalmic Sciences
A.I.I.M.S., NEW DELHI-110029
ADMISSION SLIP

UHID No. 107140832

C.R. No.

Dated the 9/1/24

Please admit Shri / Smt. / Kum. / Dr. Md. Tanveer

Sex M Age 34 in ward IB Bed No. 140 Under Prof. Dr. MSB

and Sr. Resident of the unit J whose

Provisional diagnosis is Gap E RB E Extraocular extension

(in Block Letter)

Medical Record Section



Signature of the Medical
Officer-in-charge



Dr. Rajendra Prasad Centre For Ophthalmic Sciences
ALL INDIA INSTITUTE OF MEDICAL SCIENCES (AIIMS), New
Delhi, 110029

Discharge Report
PROVISIONAL DISCHARGE CERTIFICATE

UHID : 107140832
Name: Mr MOHD TAMOOR ALI
Age/Sex: 3 years 2 mons 24 days / Male
Ward Name: 1B
Address: BADANA VADA A-MADHU P, B DEOGHAR,
JHARKHAND, INDIA

Cr No: R-006109-24
Department: R. P. Centre (Eye Centre)
Unit: Unit V
Bed No.: 140

Date of Admission: 09/02/2024 11:59:07 AM
Date of Discharge: 10/02/2024 01:30:00 PM

Drug Allergy, if any :- {}

ICD Code: C69.2
ICD Description: Malignant neoplasm Retina

Diagnosis
RE GROUP E RB (EORB)
LE WNL

Investigation

Systemic 2 CYCLES OF VEX
(LAST ON 8 JAN 2024)

Ocular

VA (CARDIFF)
RE NOT FOLLOWS LIGHT
LE 6/30 AT 50 CM
NRC REVIEW OF 04/12/23 MRI
EXTRACULAR EXTENSION PRESENT
THROUGH OCULAR COATS
180 DEGREE ABUTMENT OF OPTIC NERVE

Treatment / Operative Procedure

Date 10/02/2024

Surgery

SURGERY DEFERRED
TO PLAN FOR ENUCLEATION AFTER
COMPLETION OF 3RD CYCLE WITH
CEMRI (pct)

Condition at Discharge

Vision VA (CARDIFF)
RE NOT FOLLOWS LIGHT
LE 6/30 AT 50 CM
Anterior Seg. RE
GLOBE APPEARS SMALLER
AC DEEP
CATARACTOUS LENS

IOP

Posterior Seg.

RE DIGITALLY LOW
LE DIGITALLY NORMAL
RE GLOW PRESENT
LE DISC AND MACULA WNL. POSTERIOR POLE
NORMAL

Advice During Discharge

Follow Up AFTER THIRD CYCLE OF CHEMOTHERAPY
REPEAT MRI AFTER 2 WEEK OF CHEMO. CEMRI
BRAIN AND ORBIT FAT SUPPRESSED IN AXIAL,
CORONAL AND SAGGITAL SECTIONS WITH 2
MM CUTS PASSING THROUGH ON AND PINEAL
GLAND

Keep in Room No. 53
on Wednesday after
MRI @ 10:00 AM
all MRI files.

Prepared By Dr. NUSKAN GARG



OPR-6

Price/Unit

विभाग/Department

Name _____

100% No. 100% No.

Chief, Pediatric Medical Oncology Clinic

Depot: MEDICAL ONCOLOGY

1999

भाषा

Name: NEHED TANCHIRALI

MR. MOHD WASIM ULLAH PRAVEEN

[illegible]

Reg. Date: 01/10/2023

Citation: *Am J Surg* 2012;204:101-107.

1. **NUMBER OF LAYERS**

Wt./Date of Birth

Page 135

Return 11 (Shift Memory)

निदान/Diagnosis:

Review / Date

Rt eye EORR

उपचार/Treatment

07 DEC 7072

7/12/23

He. 90 cm
wt. 11.8 kg

CBCL/RT/LFT/vital markers

7" BM < ASD
Biopsy

7) CSF morphology

7 Bone Scan

7 ~~30 Blood donation~~ 30 दिन 200 ml
7 BUA + opthml (Blood Bank)

2 EUA + ophthalm

2 RT registration

FD on 18/12/2023

в протоц.

Dr. VESANTH VARDYA
Dept. of Medical Oncology
Dr. BRANCH AGNIS New Delhi
IARC, Registration No. 17

अंगदान-जीवन का बहुमूल्य उपहार/ORGAN DONATION - A GIFT OF LIFE

O.R.B.O., AIIMS, 26588360, 26593444, www.orbo.org Helpline - 1060 (24 hrs service)

बाहर से आने वाले रोगियों के लिए धर्मशाला की सुविधा उपलब्ध है/Dharamshala facility is available for outstation patients

जी. आर. अम्बेडकर संस्थान रोटरी कैंसर अस्पताल
 Gadkar Institute Rotary Cancer Hospital
 - अस्पताल / A.I.I.M.S. HOSPITAL

OPR-6

Patient Department
 PROHIBITED IN HOSPITAL PREMISES

MR No. 100000
 Date of Birth 10/10/1980
 Sex Male
 Age 44
 Height 170 cm
 Weight 70 kg
 Blood Group B+

Surveillance No./OPD Regn No.
 Date of Birth / Date of Birth

Diagnosis - PEORD - P/CH2NEC

Date/Time	Treatment
25/1/24	→ Had fever, now resolved. Adv: - (1) GCSF 75mg s.c. OD X 3 days - (2) Symp. Augmentin 4.5gm PO TDS - (3) F/U - on 31/1/24 CBC

HT = 91cm
 WT = 70kg

Sh. [Signature]
 [Stamp]

दिनांक Date

उपचार Treatment

LE (dominant) eye, healthy

anterior, no posty (not suitable for)

HL

• Norm EVA d/after 6 wks

(PAC) • R/a 2 wks in Rb clinic to plan for
142B (Thursday)
enucleation

New EVA
obstruction
R. eye
Q. eye

11/1/2024

(S/P R. tumor in Rb)

Rb
Lense

② FORB. S/P 2 cycles of chemotherapy
(last - 7/1/24)

Adm. POA for ② enucleation + i° implant

9/February/2024

Ward 15. 8000R

LE

नेत्र ईश्वरीय सर्वश्रेष्ठ उपहार है जिनका मनुष्य जीवन में दान करना परमश्रेष्ठ है।

इनकी पूर्ण रक्षा कीजिए ताकि ये आपकी रक्षा कर सकें।

Eyes are God's most precious gift to man kind and eye donation is the most noble deed.

Take full care of them so that they can take care of you.

दिनांक - Date

उपचार - Treatment

W/o fever x 2 days followed by
swelling of (R) UL
? Orbital Cellulitis

(62) for myent management
To show to Oculoplastic

RB Clinic

1412

24/11/22

Chela in Karna
Ash

Syn Augmentin orally BD x 5 days

18/11/22

• HU after 48 hrs.

0.25%

• Tid Sobex BD

Kindly
Accountant
in Dharm

सी.ए.सी./C.M.O.

- CEMRI orbit & brain after 1 week/10

HU ~~after~~ on Sunday. Wound is open

(20)
Dr. Ashu
under man
20

नेत्र ईश्वरीय सर्वश्रेष्ठ उपहार है जिनका मनुष्य जीवन में दान करना परमश्रेष्ठ है।

इनकी पूर्ण रक्षा कीजिए ताकि ये आपकी रक्षा कर सकें।

जूनियर रेसिडेंट / Junior Resident

आयुर्वेद शास्त्र - डॉ. विजय कश्यप

Eyes are God's most precious gift to man kind and eye donation is the most noble deed.

Take full care of them so that they can take care of you.

ब. रो. वि. कार्ड
O.P.D. Card

डा. राजेन्द्र प्रसाद नेत्र विज्ञान केन्द्र
अ. भा. आयु. सं., नई दिल्ली - 110029

Dr. Rajendra Prasad Centre for Ophthalmic Sciences
A.I.I.M.S., New Delhi-110029

यू.एच.आई.डी. संख्या
UHID No.

दृष्टि



यह अस्पताल केवल
यही अस्पताल ही है

अनुभाग व दिन
Section and Day
मंगलवार व शुक्रवार
Tuesday & Friday

V

कमरा नंबर
Cabin No.

आचार्य एम. एस. बजाज का एकक
Prof. M. S. Bajaj's Unit

रोगी का नाम Name of the Patient	पुत्र/पुत्री/पत्नी S/D/W	लिंग Sex	आयु Age	पता Address
Mohd. Tameer		M	34	107140832
दिनांक DATE	निदान DIAGNOSIS	उपचार Treatment		
21/11/23	MRI (18/11/23)	(R) Group E RB: aseptic orbital cellulitis MRI (18/11/23) - Evidence of cellulitis (+) cannot comment on extent of RB. Syp. Dexamethasone (0.5mg/kg) → 5mg BD (after meals) 5 days STOP Continue Syp. Augmentin (10mg/kg) BD x 5 days Syp. Digene TRS (1 tsp) Elad iobal → Elad FML → R/A 5 days to plan for staging MRI.		

कृपया इस कार्ड को सुरक्षित रखें तथा अस्पताल में दिखाने के समय हर वक्त साथ लायें।

Kindly keep this Card safely and bring it on your follow-up visits.

- धूम्रपान निषेध
- कूड़ा कर्कट केवल कूड़ेदान में ही डालें
- थूक न निकालें
1. No Smoking
2. Use Dustbin
3. No Spitting

Dr. R.P.C.

Dr. R. P. C. / Junior Resident
Dr. R. P. C. / Junior Resident
Dr. R. P. C. / Junior Resident

12/12/23

- Supp Hargemil plus (100mg/5ml)

5ml TDS

- plenty of oral fluids

Hand

14/12/23

Adv:

→ Review with Dr. Rachna Meel

RP Centre Malvern (A.No. 37) (Friday)

→ F/U on 18/12/23

Dr. Shrivastav

HE- 90a
HT- 11.6/9
N/AE- 14.8a



ब. रो. वि. कार्ड
OPD Card

क्वार्टर

अनुभाग व दिन
Section and Day
बुधवार व शुक्रवार
Wednesday & Friday

कमरा नंबर
Cabin No.

रोगी का नाम
Patient Name
MR. ANAND KUMAR SINGH

रोगी का पता
Patient Address
H.No. 12, Sector 12, Gurgaon



का एकक
Unit

आयु
Age

पता
Address

दिनांक DATE	निदान DIAGNOSIS	उपचार Treatment
05 DEC 2023	RE Group E Ab with extraocular (Stage II)	extra (ocular) man ON-2 (Post enucleation) No LN
01/12	Refd to Dr. Sameer Bachwa Mon/Tue for Neoadjuv EBRT Regd to Dr. Sameer Tue/Fri	RT OPD 3PM
02/12	Dr. for EUA	To review after 2 cycles of NAC

कृपया इस कार्ड को सुरक्षित रखें तथा अस्पताल में दिखाने के समय हर वक्त साथ लाएं।

Kindly keep this Card safely and bring it on your follow-up visits

- धूम्रपान निषेध 1. No Smoking
- कूड़ा कार्ड केवल कूड़ेदान में ही डालें 2. Use Dustbin
- यूकिये नही 3. No Spitting

Dr. Anand

ब. रो. वि. कार्ड

OPD Card

दृष्टि

अनुभाग व दिन

Section and Day

V

कमरा नंबर

Cabin No.

सवार व शुक्रवार

Saturday & Friday

R. P. Centre (Eye Centre)

UID: 10714007

Dept No: 20230050148981

MOHD TAMOOR ALI 37/M

AGE: MOHD WASIM INHA FRAVEEN

Date: 05/12/2023

IPC OPD-Dr. Rachna Meel

Unit-V

Ph. +R

Room No.: 32

Address: BADIANA VALA A-MADHU PUR JEEKAR, TADEH AND

Other



का एकक

it

आयु

Age

पता

Address

दिनांक
DATE

निदान

DIAGNOSIS

RE

Group E Rx with extra Ocula

उपचार Treatment

extⁿ (ocular man)

(Stage III)

ON (w)

(Rest on bility)

NO LN

O/E

Cyclo

Buphthalmus

Hyphaema

Conjunctiva

Refd to Dr Sameer

Balchhu

TRCH

Mon/Tue

for Neoadjuv

EBRT Regⁿ ↓ Dr. Sameer RTOPD TRCH

Tue/Fri

Date for EUA

To review after 2
cycles of NAC

R FMLT

कृपया इस कार्ड को सुरक्षित रखें तथा अस्पताल में दिखाने के समय हर वक्त साथ लायें।
Kindly keep this Card safely and bring it on your follow-up visits.

1. धूम्रपान निषेध
1. No Smoking

2. कूड़ा कार्ड केवल कूड़ेदान में ही डालें
2. Use Dustbin

3. थूकिये नहीं
3. No Spitting

Signature

दिनांक - Date

उपचार - Treatment

MRI (18/11/23) -

well defined (R) intraocular mass in
(R) posterior segment

No extraocular extension

Pericentral extension in (R) side i
involvement of retrobulbar fat
i involvement of (R) optic nerve

Fn (COR 2:1)

(No Me)

FLT
MR 2:3

No peripheral lesion
No clo Rb

Fn
(Falm)

COR 2:1

FLT

MR 2:3

(R) IN lattice

(R)

No clo Rb

5/11/23 Repeat CBCT after 1 week. ^{after} + brain
continue 1000 Augmentin

Kindly accommodate
in show and hold

(R) Lid FAL (3)

Red white (R)
stop accommodation

AV in 000 (32) 079 am on Tues
to discuss further plan

AV after 1 week

कनिष्ठ रेजीडेंट / Junior Resident
डॉ. राजेश प्रसाद / Dr. Rajesh Prasad
Dr. R.P. Centre for Ophthalmic Sciences
आर. पी. सी. ओ. / A.I.I.M.S., New Delhi-29

नेत्र ईश्वरीय सर्वश्रेष्ठ उपहार है जिनका मनुष्य जीवन में दाप करना परमश्रेष्ठ है। (32) रूप
इनकी पूर्ण रक्षा कीजिए ताकि ये आपकी रक्षा कर सकें।

Eyes are God's most precious gift to man kind and eye donation is the most noble deed.
Take full care of them so that they can take care of you.

1. cover for your pair

(R)



डा. बी. आर. अम्बेडकर संस्थान रोटरी कैंसर अस्पताल
Dr. B.R. Ambedkar Institute Rotary Cancer Hospital
अ.भा.अ

OPR-6

बहिन
अस्पताल के अन्दर

DR. B.R.A. (RCH) LAHORE, NEW DELHI

IRCH No. 309348

Reg Date-07/12/2023

Clinic: Palliative Medical Oncology Clinic

Clinic No. 7063/2023

Deptt. MEDICAL ONCOLOGY
(General)



UHID-107140832

दिनांक/Date of Birth

नाम/Name

नाम

Name: MOHD TAMDOR ALI

NO: MOHD WASIM ISHA PRAVEEN

Sex/Age: M/1Y

Room: 11 (Shift: Morning)

Address: RADANA VADA A-MADHUL PUR DEOGHAR, BHARKHANDI
INDIA

निदान/Diagnosis:

Rt eye EORB

दिनांक/Date

उपचार/Treatment

07 DEC 2023

7/12/23

HE. 90C-
MC 11-8/19

CBCL RFT/LFT viral marker

BM & ASD

Biopsy

CSF morphology

Bone Scan

3 C Blood donation 3 बीतल खून
दान

2 EUA + ophthal

(Blood Bank)

2 RT registration

FO on 16/12/2023

[Signature]

Dr. JESHI VADYA
Deptt. of Medical Oncology
Dr. BRABHAI AIMS New Delhi
DMC Registration No. 1173

अंगदान-जीवन का बहुमूल्य उपहार/ORGAN DONATION - A GIFT OF LIFE

O.R.B.O., AIIMS, 26588360, 26593444, www.orbo.org Helpline - 1060 (24 hrs service)

बाहर से आने वाले रोगियों के लिए धर्मशाला की सुविधा उपलब्ध है/Dharamshala facility is available for outstation patients

ब. रो. वि. कार्ड
O.P.D. Card

डा. राजेन्द्र प्रसाद नेत्र विज्ञान केन्द्र
अ. मा. आयु. सं., नई दिल्ली - 110029

Dr. Rajendra Prasad Centre for Ophthalmic Sciences
A.I.I.M.S., New Delhi-110029

यू.एच.आई.डी. संख्या
UHID No.

आचार्य एम. एस. बजाज का एकक
Prof. M. S. Bajaj's Unit



अनुभाग व दिन
Section and Day
मंगलवार व शुक्रवार
Tuesday & Friday

V

कमरा नंबर
Cabin No.

रोगी का नाम Name of the Patient	पुत्र/पुत्री/पत्नी S/D/W	लिंग Sex	आयु Age	पता Address
Mohd. Tanveer		M	34	107140832
दिनांक DATE	निदान DIAGNOSIS	उपचार Treatment		
21/11/23	MRI (18/11/23)	(R) Group 1 RB: aseptic orbital cellulitis Evidence of cellulitis (+) comment on extent of RB Dayp Omnacortil (0.5mg/kg) → 5mg BD (after meals) 5 days STOP Continue Dayp Augmentin (10mg/kg) BD x 5 days Dayp digene TRS (14p) Elad iabel → Elad FML → R/A 5 days to plan for staging MRI		

Parent screening / dilate both parents

कृपया इस कार्ड को सुरक्षित रखें तथा अस्पताल में दिखाने के समय हर वक्त साथ लायें।

Kindly keep this Card safely and bring it on your follow-up visits.

- धूम्रपान निषेध 1. No Smoking
- कूड़ा कर्कट केवल कूड़ेदान में ही डालें 2. Use Dustbin
- थूकिये नहीं 3. No Spitting

Dr. R.P.C.

Dr. Rajendra Prasad Centre for Ophthalmic Sciences
A.I.I.M.S., New Delhi-110029



Department of Nuclear Medicine and PET-CT
All India Institute of Medical Sciences
New Delhi, India

Patient Name: MOHD TAMOOR ALI		Age/Sex: 3Y/M
Study ID: MDP-47-20444-24	UHID: 107140832	Date: 03.01.2024

Indication: EORB of right eye, bone scan for metastatic work-up

^{99m}Tc - MDP WHOLE BODY BONE SCAN

Findings:

- Diffuse linear radiotracer concentration noted in the growth plates-physiological
- Normal radiotracer distribution noted throughout the skeleton
- Bilateral kidneys are visualized.

IMPRESSION:

- No definite scan evidence of distant osteoblastic skeletal metastases in the present study.

Senior Resident



अखिल भारतीय आयुर्विज्ञान संस्थान, नई दिल्ली
ALL INDIA INSTITUTE OF MEDICAL SCIENCES, NEW DELHI
NATIONAL CANCER INSTITUTE

UID:	107140832	Sex:	Male
Patient Name:	Mr MOHD TAMOOR ALI	Sample Received Date:	08/12/2023 05:18 PM
Age:	1 years, 22 days	Department:	B. P. Cancer Clinic & Center
Unit Name:	Unit-V	Unit Incharge:	MLN Gupta
Lab Name:	NCT CORE LAB	Lab Sub Centre:	
Reg. Date:	16/11/2023 09:42 AM	Sample Collection Date:	08/12/2023 01:14 PM
Report Generated Date:	08/12/2023 10:41 pm	Dept / IRLH No:	20210050148981
Recommended By:	Mr. mittal	Lab Reference No:	689

Sample Details : S081223421

Report

Test Name	Result	Comment	Normal Range
HBsAg	0.140 Index		• > 1 Index Reactive • < 1 Index Non-reactive
HIV 1 & 2 Ag/Ab Combo	<0.050 Index		• > 1 Index Reactive • < 1 Index Non-reactive
HCV IgG	0.060 Index		• <= 0.8 Non Reactive Index • >= 1 Reactive Index
LFT			
TOTAL BILIRUBIN	0.300 mg/dL		• 0.1 - 1.2 mg/dL
DIRECT BILIRUBIN	0.100 mg/dL		• < 0.3 mg/dL
INDIRECT BILIRUBIN	0.2 mg/dL		• < 0.9 mg/dL
SGPT ALT	23 U/L		• 10 - 49 U/L
SGOT AST	35 U/L		• < 34 U/L
TOTAL PROTEIN	8.200 g/dL		• 5.7 - 8.2 g/dL
ALKALINE PHOSPHATASE	167 U/L		• 46 - 116 U/L
ALBUMIN	1.4		• 2.5 - 3.4 g/dL
A/G Ratio	1.41176 ratio		• 1.2 - 2.2 ratio
gamma globulin	4.800 g/dL		• 3.2 - 4.8 g/dL
Gamma-Glutamyl Transferase	15		• < 73 U/L
RFT			
CREA	27.800 mg/dL		• < 50 mg/dL
CREATININE	0.220 mg/dL		• 0.7 - 1.3 mg/dL
CALCIUM	9.500 mg/dL		• 8.7 - 10.4 mg/dL
PHOSPHOROUS	5.000 mg/dL		• 2.4 - 5.1 mg/dL
SODIUM (Na+)	137 mmol/L		• 132 - 146 mmol/L
POTASSIUM (K+)	4.800 mmol/L		• 3.5 - 5.5 mmol/L
CHLORIDE (CL-)	102 mmol/L		• 99 - 109 mmol/L
Uric Acid	4.000 mg/dL		• 3.7 - 9.2 mg/dL

Over All Comment

